

## Correction to: A Rare Case of Bladder Tumor: Squamous Cell Papilloma

Görkem Akça<sup>1</sup>, Hakkı Uzun<sup>1</sup>, Hasan Güçer<sup>2</sup>, Eyüp Dil<sup>1</sup>, Selim Yazar<sup>1</sup>, Erdem Orman<sup>1</sup>

<sup>1</sup>Department of Urology, Recep Tayyip Erdoğan University Training and Research Hospital, Rize, Türkiye

<sup>2</sup>Department of Pathology, Recep Tayyip Erdoğan University Training and Research Hospital, Rize, Türkiye

Submitted: 2025-07-03

Accepted: 2025-08-04

**Corresponding Author;**

**Görkem Akça, MD**

**Address:** Recep Tayyip Erdoğan  
University Training and Research  
Hospital, Department of Urology,  
Rize, Türkiye

**E-mail:** [gakca7@hotmail.com](mailto:gakca7@hotmail.com)

**ORCID**

G.A. [0000-0002-7019-4264](https://orcid.org/0000-0002-7019-4264)

H.U. [0000-0002-5189-3166](https://orcid.org/0000-0002-5189-3166)

H.G. [0000-0002-9122-379X](https://orcid.org/0000-0002-9122-379X)

E.D. [0000-0001-7739-4253](https://orcid.org/0000-0001-7739-4253)

S.Y. [0000-0002-9843-9008](https://orcid.org/0000-0002-9843-9008)

E.O. [0000-0003-1422-7137](https://orcid.org/0000-0003-1422-7137)

In the published PDF version of the A Rare Case of Bladder Tumor: Squamous Cell Papilloma, Figures 1, 2, and 3 were inadvertently omitted due to a publisher error.

We apologize to our readers and the research community for this oversight. A corrected and complete version of the article, which includes the missing visuals, has been re-published with this erratum notice.

The purpose of this correction is to maintain an accurate scientific record.

Corrected version can be accessed via the following link: <https://doi.org/10.33719/nju1630050>

**REFERENCE**

Akca G, Uzun H, Gucer H, Dil E, Yazar S, Orman E. A Rare Case of Bladder Tumor: Squamous Cell Papilloma. New J Urol. 2025;20(2):117-120. doi: <https://doi.org/10.33719/nju1630050>



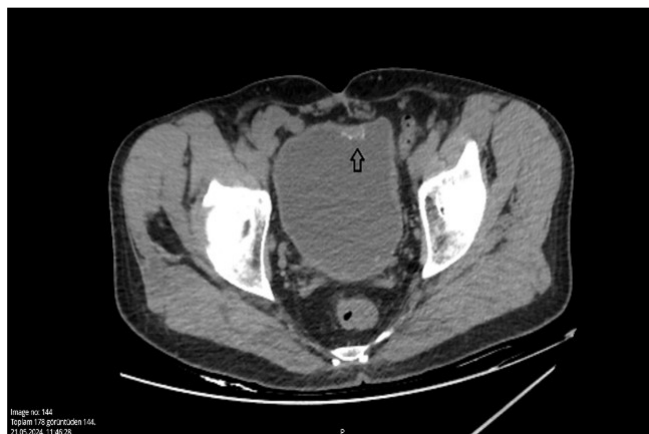

**Figure 1.** CT image depicting a lesion in the anterior wall of the bladder.



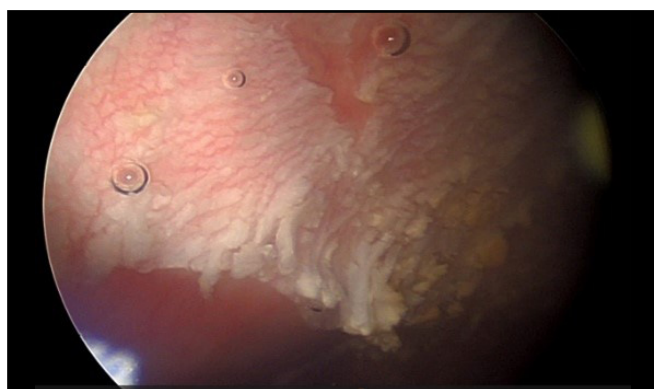

**Figure 2.** Cystoscopic image of the lesion



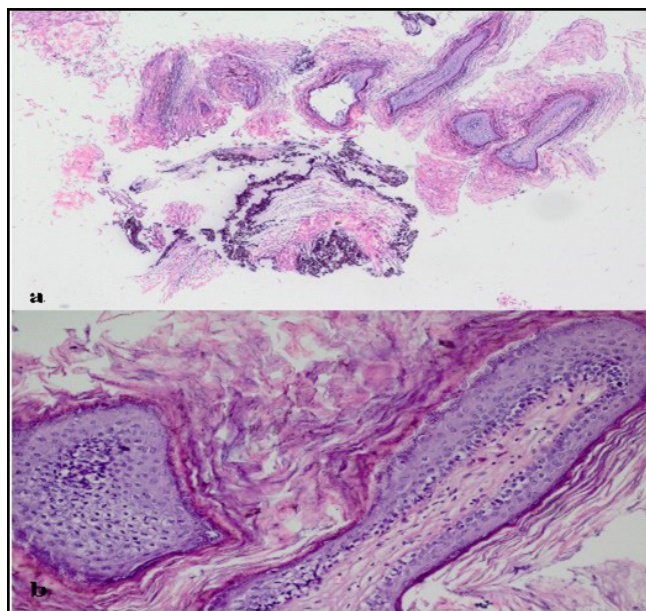

**Figure 3.** Papillary structures lined with squamous epithelium composed of benign appearing squamous cells and thick calcified keratin layers.